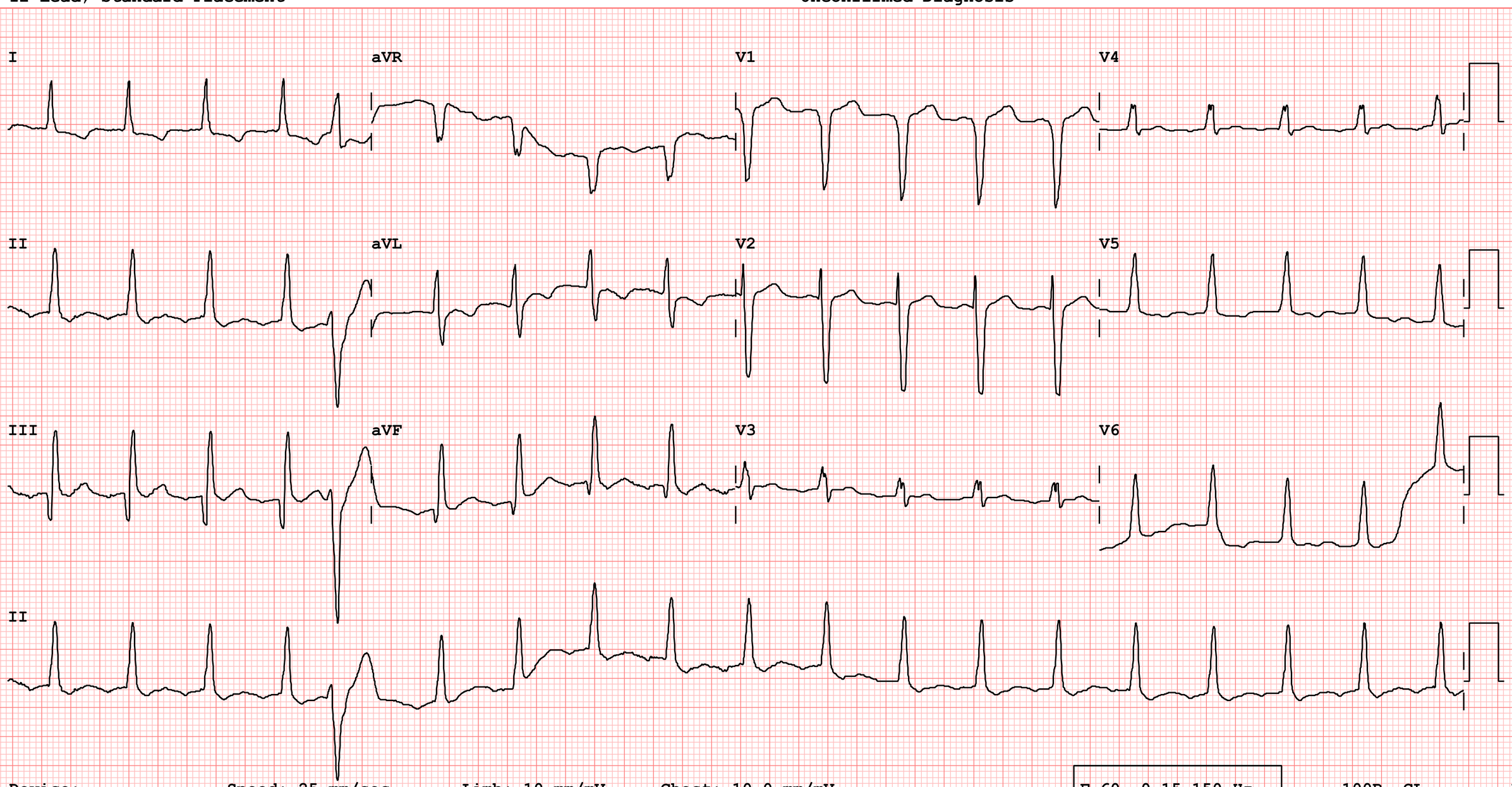
CHERUKU SAROJINIDEVI 15/07/2024 11:12:32

75 Years Female SRINIVASA HEART CENTRE,HNK,WGL.

Rate	114	. SINUS OR ECTOPIC ATRIAL TACHYCARDIA.....P axis (-45,135), rate> 99
RR	526	. VENTRICULAR PREMATURE COMPLEX.....V complex w/ short R-R interval
PR	168	. INFERIOR INFARCT, OLD.....Q >35mS, II III aVF
QRSD	103	. LATERAL LEADS ARE ALSO INVOLVED.....lat Q or ST-T abnormalities
QT	300	. BASELINE WANDER IN LEAD(S) V6
QTcB	414	
QTcF	372	
--AXIS--		
P	244	
QRS	59	
T	164	

- ABNORMAL ECG -

12 Lead; Standard Placement Unconfirmed Diagnosis



Device: Speed: 25 mm/sec Limb: 10 mm/mV Chest: 10.0 mm/mV F 60~ 0.15-150 Hz 100B CL P?